Pressure sensitive and pressure tolerant areas of the TT stump

ANTERIOR VIEW



 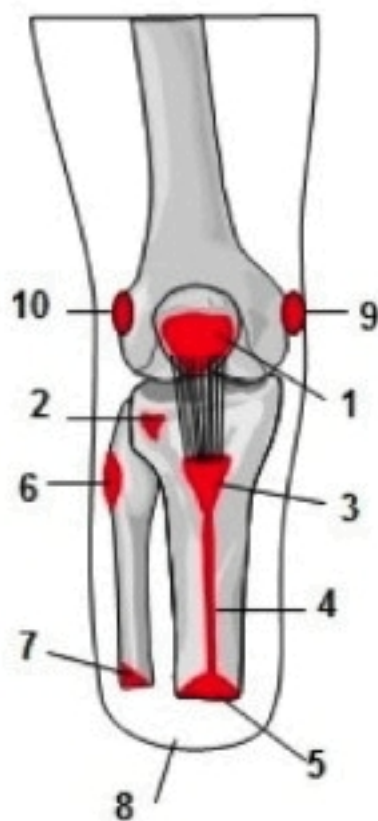  Pressure sensitive

- 1 - PATELLA
- 2 - LATERAL TIBIAL CONDYLE
- 3 - TIBIAL TUBEROSITY
- 4 - TIBIAL CREST
- 5 - ANTERIOR-DISTAL END OF TIBIA
- 6 - FIBULAR HEAD
- 7 - DISTAL END OF FIBULA
- 8 - DISTAL END OF STUMP WITH SURGICAL SUTURE
- 9 - MEDIAL FEMORAL CONDYLE
- 10 - LATERAL FEMORAL CONDYLE

LATERAL VIEW



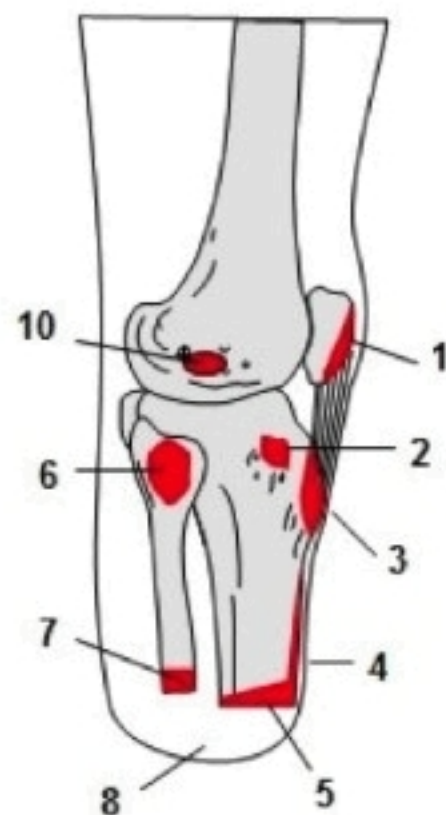

ANTERIOR VIEW



 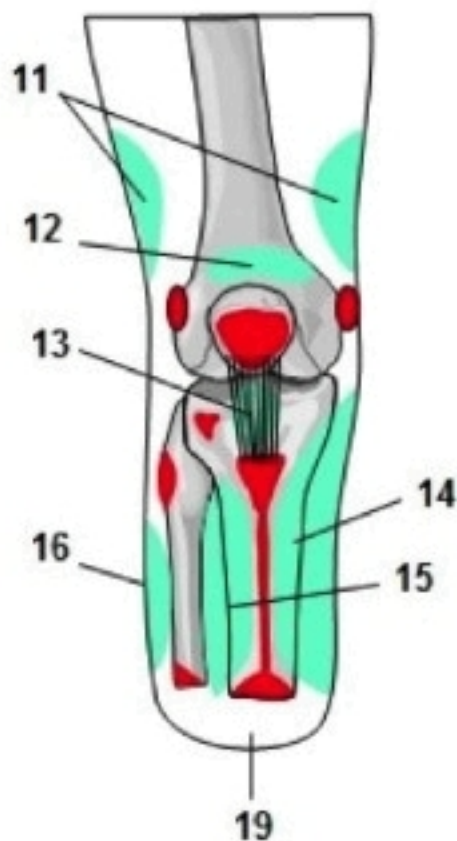  Pressure tolerant

- 11 - SUPRACONDULAR AREAS
- 12 - SUPRAPATELLAR AREA
- 13 - PATELLAR TENDON
- 14 - MEDIAL FLARE OF TIBIA
- 15 - LATERAL FLARE OF TIBIA
- 16 - LATERAL FLARE OF FIBULA
- 17 - POSTERIOR AREA OF THE STUMP
- 18 - POPLITEAL AREA (**GENTLY!**)
- 19 - DISTAL END OF STUMP FOR TOTAL CONTACT SOCKET (**NO PRESSURE, CONTACT ONLY!**)

LATERAL VIEW

